

# AI-Based Fibroid Detection System

Upload an ultrasound image for analysis.

Upload Ultrasound Image

  Uterine...opy316.jpg   +

41.1KB



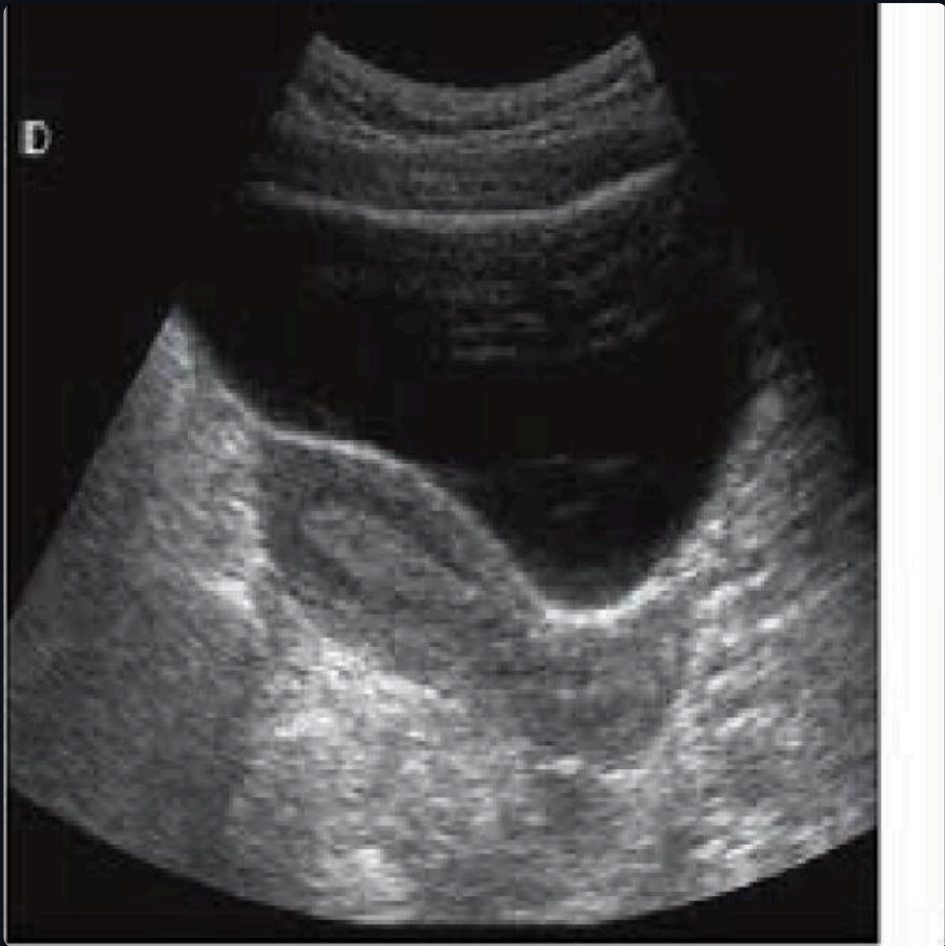

Uploaded Image

## Prediction Result

Fibroid Detected (83.48%)

## Morphological Analysis

Shape: Oval

Severity: Low

Clinical Remark: Small localized lesion pattern.

## Grad-CAM Heatmap



 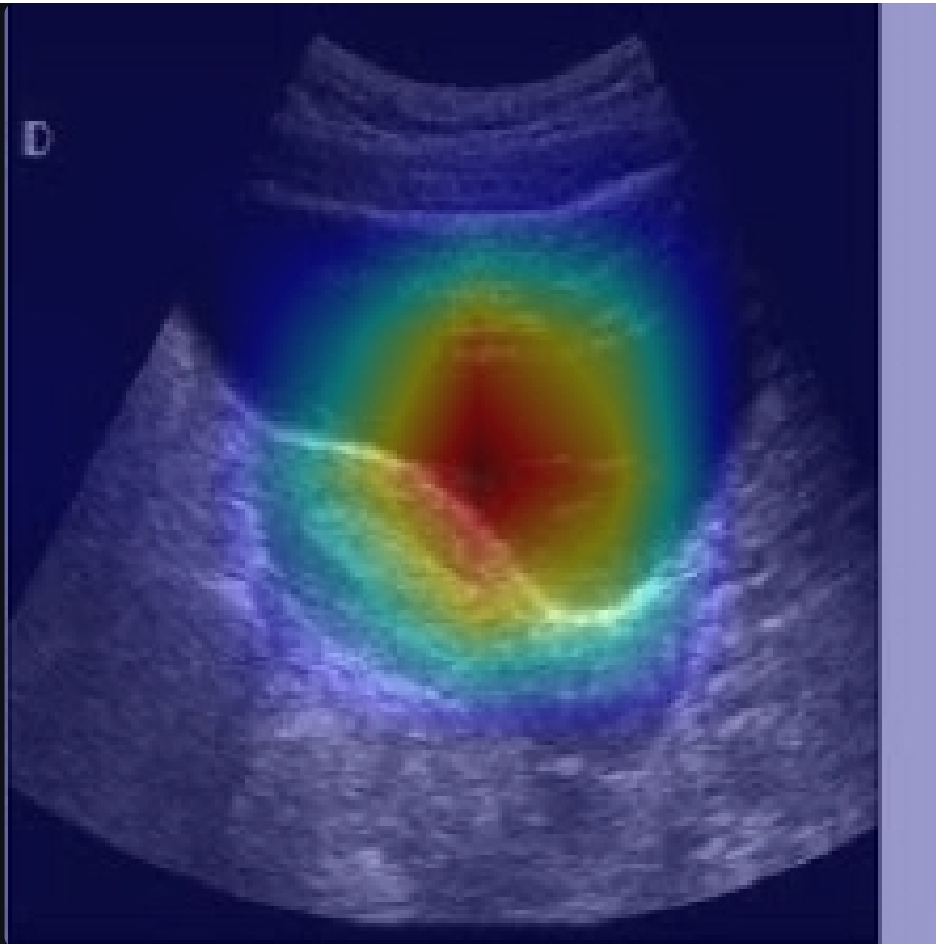  Download AI Report